

Dr Melançon: A series of Balo's typical MRI appearance

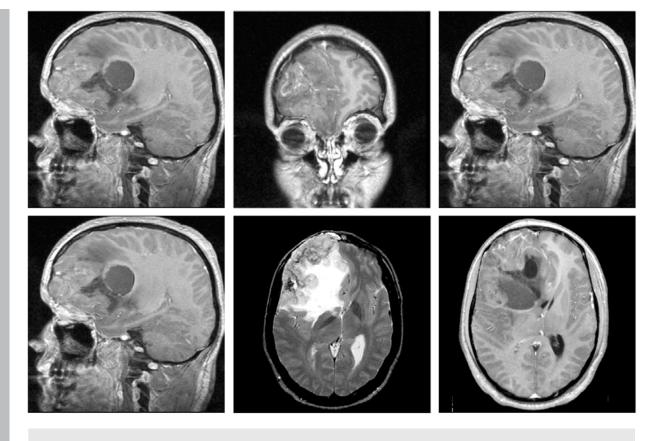

Dr Melançon: Papillary glioneuronal tumour

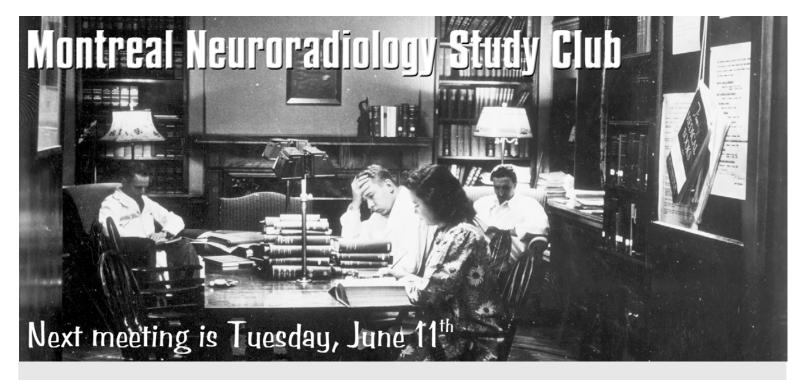

Cases discussed at the May Study Club ...

DR LEVENTAL:

 Cranial epidural lesion of extramedullary hematopoiesis in a case of polycythemia vera (images will be shown in next bulletin)

DR MELANÇON:

A case of Balo's concentric sclerosis

∧ An unusual brain tumour

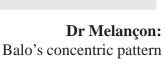

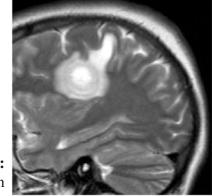

Those who attended the meeting:

Drs Vezina, Levental, Ferraris, Rosati, Caire, Lafontaine, Melançon, and Mr D'Onofrio from Berlex. Attendance was limited, due to the ASNR meeting in Vancouver.

PLEASE NOTE THAT THE
MEETING STARTS AT 6PM–18HRS and
don't forget to sign the attendance sheet

You can bring your cases on films or CD's

R.S.V.P. by

calling 398•1908 or faxing 398•2829

This study club is made possible from a contribution by

BERLEX CANADA INC.

FUTURE MEETINGS:

Berlex is looking at BTRC as site of eventual CHUM-MUHC meeting